

ORIGINAL ARTICLE

Early treatment response of breast cancer brain metastases to gamma knife stereotactic radiosurgery

✉ Jovanović Marija^{ID 1, 4}, Davidović Kristina^{ID 1, 4}, Petković Ana^{ID 2}, Šeha Biljana^{ID 2}, Jeremić Danilo^{ID 3, 4}, Milićević Mihailo^{ID 2, 4}, Bogdanović Ivan^{ID 2, 4}, Rosanda Ilić^{ID 2, 4}

¹ University Clinical Center of Serbia, Center of Radiology, Belgrade, Serbia

² University Clinical Center of Serbia, Clinic for Neurosurgery, Belgrade, Serbia

³ Institute of Orthopedics Banjica, Belgrade, Serbia

⁴ University of Belgrade, Faculty of Medicine, Belgrade, Serbia

Received: 16 July 2024

Revised: 06 August 2024

Accepted: 19 August 2024



Check for updates

Funding information:

The authors received no specific grant from any funding agency in the public, commercial, or not-for-profit sectors.

Copyright: © 2024 Medicinska istraživanja

Licence:

This is an open access article distributed under the terms of the Creative Commons Attribution License (<https://creativecommons.org/licenses/by/4.0/>), which permits unrestricted use, distribution, and reproduction in any medium, provided the original author and source are credited.

Competing interests:

The authors have declared that no competing interests exist

✉ Correspondence to:

Jovanovic Marija

University Clinical Center of Serbia, Center of Radiology,

2 Pasterova Street, Belgrade, Serbia

Email: macvanskimarija@yahoo.com

Summary

Introduction: Brain metastases represent the most common intracranial malignancy in the adult population, while breast cancer represents the leading cause of brain metastases among women. Brain metastases have increased in recent years due to improved therapeutic control of systemic disease and better diagnostic tools. Stereotactic radiosurgery (SRS) is used in patients with brain tumors to achieve local disease control, preserve the quality of life, and extend patient survival. This study aimed to evaluate the effects of SRS in patients with brain metastases from breast cancer through analysis of magnetic resonance imaging (MRI) parameters of the brain.

Methods: Brain MRI was conducted in 30 adult female patients before and 3-6 months after SRS treatment. Radiological analysis was used to estimate lesion volumes before and after SRS.

Results: Patients were categorized into four groups based on therapeutic response: 1 - complete response (CR) with loss of the lesion, 2 - partial response (PR) with more than 50% reduction in lesion volume, 3 - disease progression (PD) with more than 25% increase in lesion volume, 4 - stable disease (SD) if the patient did not display PR or PD. Among all patients, it was found that CR was present in 0 (0%), PR in 15 (50%), PD in 1 (3%), and SD in 14 (47%) patients. Following the SRS treatment, a statistically significant reduction in tumor volume was observed ($p < 0.001$).

Conclusion: Radiological volumetric analysis of brain metastases after SRS showed a statistically significant reduction in lesion volume, demonstrating effective local disease control.

Keywords: brain metastases, breast cancer, stereotactic radiosurgery, magnetic resonance imaging



INTRODUCTION

Brain metastases represent the most common intracranial malignancy in the adult population, while breast cancer represents the leading cause of brain metastases among women (1, 2). Brain metastases from breast cancer occur in 20-40% of cases during the disease, with a higher risk in patients older than 41 years, those with human epidermal growth factor receptor 2 (HER2) positive or triple-negative breast cancer subtypes, and those with existing metastases at 2-3 extracranial sites (1-3). Approximately 50% of brain metastases from breast cancer are solitary, while multicentric lesions occur in the remaining cases (1). The increase in brain metastases over the last decade can be attributed to advancements in therapeutic modalities, longer patient survival, improved lesion detection, and more frequent use of magnetic resonance imaging (MRI) of the brain (1, 4, 5).

Stereotactic radiosurgery (SRS) is currently the method of choice for the non-invasive treatment of brain metastases, providing local disease control with minimal toxicity to the surrounding brain structures (4). It involves delivering a high dose of focal Gamma radiation to a precisely defined volume, typically in a single fraction, in patients with 1-10 brain metastases totaling less than 15 ml in volume. Assessing the effect of SRS on brain metastatic lesions is crucial for planning further local and systemic therapies for patients, with MRI of the brain being a pivotal method both for diagnosis and for therapeutic planning and post-therapy monitoring of patients.

In recent years, various research groups have proposed different criteria to achieve more objective measures for evaluating the post-therapy response of brain tumors (6-18). Many authors, including the leading RANO (The Response Assessment in Neuro-Oncology) working group, advocate for linear 1-dimensional (1D) or 2-dimensional (2D) models of analysis by measuring 1 or 2 largest diameters of the lesion (6-12) while volumetric 3-dimensional (3D) analysis has been performed in fewer individual studies (13-20). Given that brain metastasis is treated with SRS based on its volume, volumetric analysis is the most objective method for evaluating tumor response to applied therapy (21, 22).

Although the number of studies confirming the significance of volumetric measurements of lesions is increasing, most focus on analyzing metastases regardless of their primary origin (13-20). To date, only two studies have specifically addressed the volumetric analysis of metastatic lesions from breast cancer (23, 24). Therefore, this study aimed to assess the early therapeutic effect of SRS in local disease control of brain metastases originating from breast cancer through MRI volumetric analysis, thereby contributing to the scientific literature in this field.

MATERIALS AND METHODS

A retrospective study was conducted at the Department of Magnetic Resonance Imaging at the Center for Radiology of the University Clinical Center of Serbia (UCCS) involving 30 adult female patients with solitary brain metastases originating from breast cancer. The study was approved by the Ethics Committee of UCCS (number 1264/12).

From 2023 to 2024, all patients underwent stereotactic radiosurgery (SRS) treatment at the Department of Stereotactic Neurosurgery—Gamma Knife Center for Neuro-oncology, Clinic of Neurosurgery, UCCS. The average dose of focused SRS radiation delivered was 20 Gy.

MRI of the brain was performed for all patients before and 3-6 months after SRS using a 3 Tesla MRI with a 32-channel head coil. The MRI protocol for intracranial examination included: axial and sagittal T2-weighted imaging (T2WI) [time of echo/time of recovery (TE/TR) = 5000/98 ms, slice thickness/gap = 5/1 mm, field of view (FOV) = 23 cm], axial T1-weighted imaging (T1WI) [TE/TR = 220/4.8 ms, slice thickness/gap = 5.1 mm, FOV = 23 cm], coronal T2-weighted FLAIR (fluid-attenuated inversion recovery) sequence [TE/TR = 9000/97 ms, time of inversion (TI) = 2500 ms, slice thickness/gap = 5/1 mm, FOV = 23 cm], and diffusion-weighted imaging (DWI) [TR/TE = 3800/68 ms, slice thickness/gap = 5/1 mm, FOV = 23 cm] with b-values of 0 and 1000 s/mm², along with calculation of apparent diffusion coefficient (ADC) maps.

Following intravenous administration of gadolinium-based contrast agent (0.1 mmol/kg body weight; gadobutrol; Gadovist, Bayer, UK), a three-dimensional T1-weighted MPRAGE (magnetization-prepared rapid acquisition gradient-echo) sequence [TE/TR = 2400/3.6 ms, TI = 1000 ms, slice thickness/gap = 5/1 mm, FOV = 24 cm] was acquired.

Brain MRI findings were analyzed using commercial software (Syngo Via, Siemens, Germany). Lesion dimensions were measured on post-contrast T1-weighted images, calculating the anteroposterior (d1), laterolateral (d2), and craniocaudal (d3) diameters in millimeters. Lesion volume was calculated using the formula:

$$V = \frac{3}{4} \pi \times d1/2 \times d2/2 \times d3/2.$$

Figure 1 shows a representative MRI image of the brain in a patient with brain metastasis before and after SRS.

Statistical analysis

Descriptive and analytical statistical methods were used in this study. Central tendency measures (mean) and dispersion measures (standard deviation, SD) were used for continuous numerical variables. Categorical variables

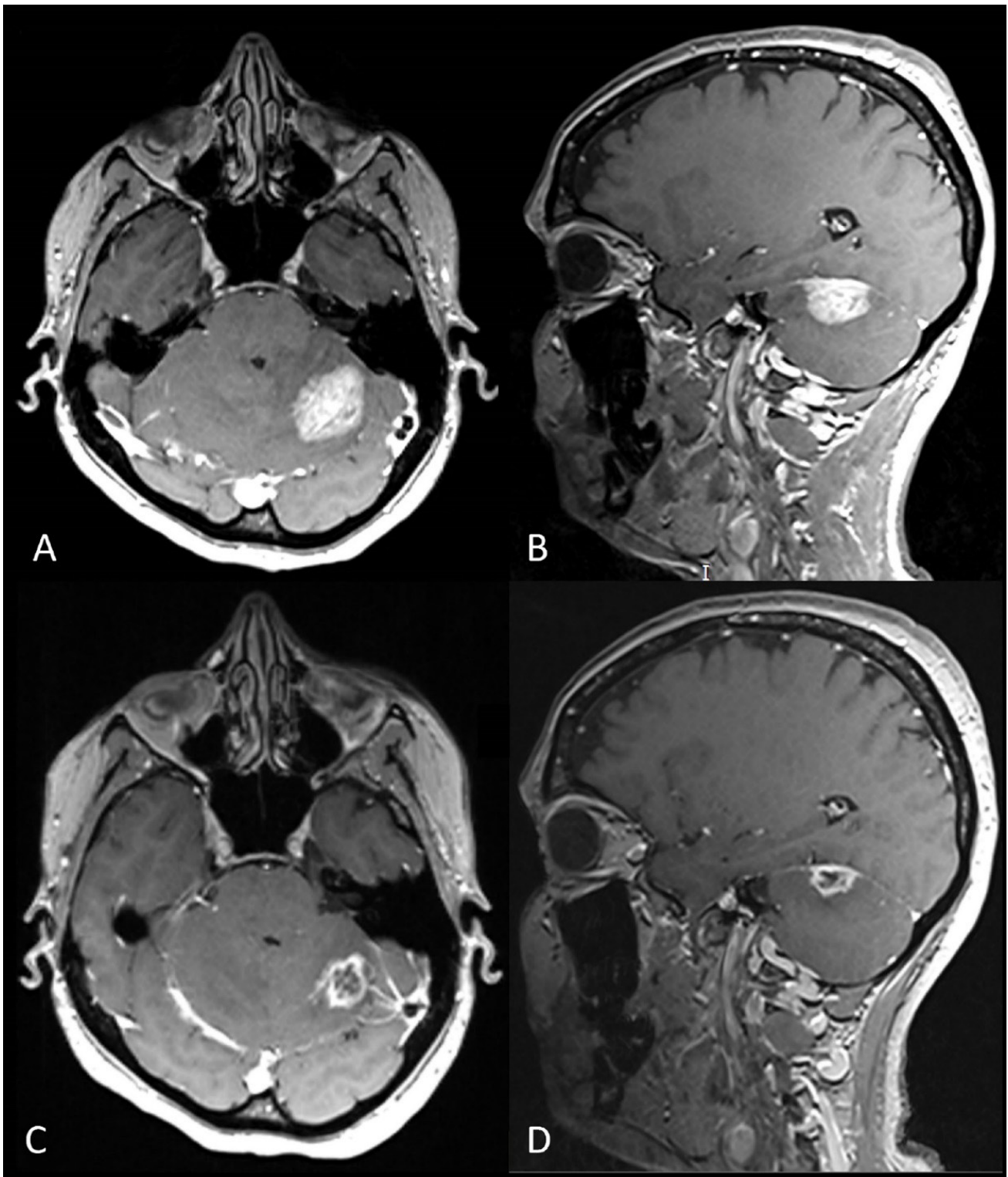

Figure 1. MRI of brain metastasis before and 3 months after SRS in a 57-year-old patient with breast carcinoma. (A) Axial postcontrast T1WI before SRS, (B) sagittal postcontrast T1WI before SRS, (C) axial postcontrast T1WI after SRS, (D) sagittal postcontrast T1WI after SRS. Expansive lesion in the left cerebellar hemisphere with inhomogeneous postcontrast enhancement and edema, with partial response (PR) after SRS.

were presented as absolute numbers with percentages. Results were presented in tables and graphs. All data were analyzed using SPSS 20.0 (IBM Corp., Armonk, NY) and R 3.4.2 (R Core Team, Vienna, Austria) statistical software packages. A value of less than 0.05 for type-1 statistical error was considered statistical significance (α) for hypothesis testing.

RESULTS

The study included a total of 30 female patients with solitary brain metastases originating from breast cancer. The average age of the participants was 60 (ranging from 46 to 64 years).

Table 1. Arithmetic mean value and standard deviation (SD) of lesion diameter and volume before and after SRS size (statistically significant change - $p<0.001$).

	AP1 (mm)	AP2 (mm)	LL1 (mm)	LL2 (mm)	CC1 (mm)	CC2 (mm)	V1 (cm3)	V2 (cm3)	%
Mean	13.53	10.87	12.77	9.53	12.43	9.30	1.57	0.77	46.87
SD	8.48	8.61	8.55	7.59	8.55	5.76	2.81	1.58	23.81

Following the SRS treatment, a statistically significant change in tumor volume was observed, indicating a significant reduction in lesion size ($p<0.001$). The mean with standard deviation of lesion diameters and volumes before and after SRS is presented in **Table 1**, and the change in brain metastasis volume values before and after SRS expressed in cm^3 is shown in **Graph 1**.



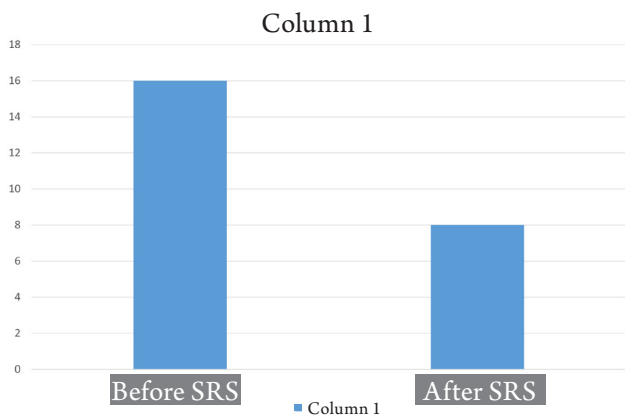

Graph 1. Volume changes of brain metastasis before and after SRS in cm^3 size (statistically significant change – $p<0.001$).

By calculating the percentage change in lesion volume values before and after SRS, patients were categorized into 4 groups based on therapeutic response: 1 - Complete Response (CR), 2 - Partial Response (PR) with more than 50% reduction in lesion volume, 3 - Progressive Disease (PD) with more than 25% increase in lesion volume, 4 - Stable Disease (SD) if the patient's condition



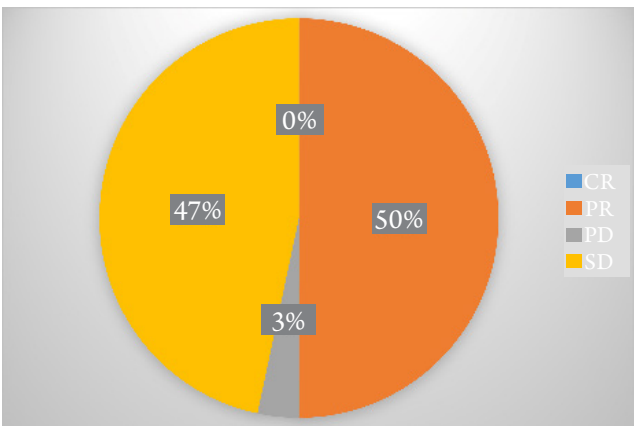

Graph 2. Therapeutic response of brain metastasis after SRS in percentages.

CR – complete response, PR – partial response, PD – progressive disease, SD – stable disease

did not meet PR or PD criteria. Among the total number of patients, it was found that CR was present in 0 patients (0%), PR in 15 patients (50%), PD in 1 patient (3%), and SD in 14 patients (47%).

The distribution of therapeutic responses in patients with solitary brain metastases from breast cancer after SRS, expressed in percentages, is illustrated in **Graph 2**.

DISCUSSION

In this study, we analyzed changes in brain metastasis volumes before and 3-6 months after SRS therapy in patients with primary breast cancer. By evaluating brain MRI parameters, the study enabled the assessment of lesion size changes and therapeutic responses to SRS. Radiological and statistical analyses confirmed a significant reduction in metastatic lesion volume shortly after SRS, validating its effectiveness in local disease control of brain metastases.

SRS is a preferred therapeutic modality for treating brain metastases, used either as monotherapy or adjunctive therapy alongside whole-brain radiotherapy (WBRT) or surgical resection (1, 4, 25, 26). WBRT, known for its significant neurotoxic effects, can lead to long-term neurocognitive decline and cerebellar dysfunction in treated patients. Furthermore, due to these potential side effects, its clinical use has been limited to palliative care settings (1).

In contrast, SRS delivers a high dose of focal Gamma radiation to a precisely defined volume, achieving local disease control with minimal toxicity to surrounding healthy brain structures. It is typically recommended for patients with a good clinical status and up to 4 brain metastases or up to 10 lesions with a total volume not exceeding 15 ml (1, 4, 25, 26). SRS is most commonly delivered as a single radiation fraction ranging from 15 to 24 Gy. In contrast, 2-5 fractions are recommended for larger lesions (>3 cm in diameter), lesions near critical structures like the brainstem, optic nerves, or optic chiasm, or in patients who have previously received cranial radiation therapy (1, 4, 25). The primary goals of SRS are long-term local tumor control, improved quality of life, and extended patient survival. As a result, the use of SRS for treating brain metastases has significantly increased.

In local disease control, SRS and surgical treatments are competitive therapeutic approaches. Neurosurgical tumor resection favors scenarios such as unknown pri-

mary tumors, unreliable neuroradiological lesion diagnosis, large cystic or necrotic lesions, the need for high-dose corticosteroid therapy, significant compressive effects of the lesion on surrounding structures, or the necessity for lesion molecular profiling for therapeutic purposes. Despite studies demonstrating the benefits of surgical resection, many patients are not optimal candidates due to their poor overall medical condition, other medical comorbidities, inaccessible tumor locations, or multiple intracranial metastases, with some patients declining surgical treatment due to high risks.

Assessing the effect of SRS therapy on brain metastases is crucial for planning both local and systemic therapies for patients, with MRI of the brain being the most precise method for evaluating post-therapeutic findings. Over the recent years, several working groups have proposed various criteria to achieve more objective, quantitative radiological assessments of tumor response post-therapy. These models typically include analyzing brain tumor responses on post-contrast T1W MRI sequences. The World Health Organisation (WHO), McDonald's, The Response Evaluation Criteria In Solid Tumors (RECIST), and The Response Assessment in Neuro-Oncology (RANO) working groups have developed linear models for analyzing brain tumor response post-therapy. In contrast, volumetric analysis has been conducted in fewer individual studies (6-11, 13-18). By measuring one (unidimensional, 1D) or two (bidimensional, 2D) maximum tumor diameters on post-contrast T1W MRI sequences, 1D RECIST and 2D RANO analyses define CR as complete absence of the lesion post-therapy, PR as at least a 30% reduction in the largest diameters of the lesion, PD as at least a 20% increase in the largest diameters of the lesion, and SD as a state not classified as PR or PD (8-10, 27). According to the WHO and McDonald working groups, 2D tumor analysis defines CR as a complete absence of the lesion post-therapy, PR as at least a 50% reduction in the largest diameters of the lesion, PD as at least a 25% increase in the largest diameters of the lesion, and SD as a state that is not classified as PR or PD (7, 9, 27). While the aforementioned authors performed 1D or 2D measurements of brain metastasis size, the authors of this study conducted 3D measurements with lesion volume calculation, followed by therapeutic response classification according to the WHO and McDonald working groups.

Follwell et al. were among the first to analyze the volume of 178 brain metastases of various primary origins in 70 patients treated with SRS (18). They compared the therapeutic response of brain metastases based on 1D RECIST criteria and 3D lesion volume, defining PD as a condition with a 71.5% increase in lesion volume, PR as a 58.5% decrease in lesion volume, and SD for those lesions that were neither PD nor PR. Over a two-year follow-up, they found that assessing brain metastasis therapeutic response to SRS based on changes in lesion volume was

more accurate than using 1D RECIST criteria. Popat et al. emphasize the importance of calculating brain metastasis volumes as a prerequisite for assessing the feasibility of SRS, as reflected in the mandatory analysis for evaluating the therapeutic effect of SRS applied in this study (21).

The significance of volumetric measurements of metastatic lesions has increased in recent years, although most studies have focused on analyzing metastases regardless of their primary origin (13-20). Only two studies have been published and examining the volume of brain metastases originating from breast cancer (23, 24).

Maucevic et al. studied the volume of solitary and multiple brain metastases originating from breast cancer after SRS in 151 patients (23). However, the authors of this study did not clearly define tumor response based on changes in lesion volume after SRS was applied. In contrast to the Maucevic study, the authors of this study analyzed brain metastases originating from breast cancer with a more complex classification of therapeutic responses.

Consistent with the results of this study, Kowalchuk et al. demonstrated that SRS of solitary and multiple brain metastases significantly reduces lesion volume after therapy in patients with triple-negative breast cancer (24). The authors explained that the low overall survival during the seven-month follow-up of these patients could be explained by systemic disease progression rather than a local progression of intracranial metastasis after SRS treatment. Given the advancements in systemic therapy development for this triple-negative breast cancer subtype, greater effectiveness of SRS in treating brain metastases in these patients is expected in the future (1, 24). In contrast to the aforementioned study, the authors of this study analyzed only solitary brain metastases regardless of the histopathological subtype of breast cancer.

This current study has several limitations. The sample size was small, and the study included patients with metastases originating from primary breast tumors regardless of their histopathological subtype. The study was limited to analyzing conventional MRI parameters, while advanced MRI techniques such as diffusion, susceptibility, MR spectroscopy, and perfusion were not applied. Lastly, clinical evaluation of patient performance status, progression-free survival, quality of life, and overall survival was not analyzed.

Further research on the changes in brain metastasis volume before and after SRS in a more significant number of patients, grouped by histopathological subtypes of primary tumors, with analysis of multiple parameters of conventional and advanced MRI techniques and longer patient follow-up, would facilitate the development and clinical application of radiological methods in post-therapeutic monitoring of patients with brain metastases.

CONCLUSION

This study has demonstrated that SRS therapy in patients with brain metastases originating from breast cancer leads to a statistically significant reduction in lesion volume in the early post-therapy period, confirming the validity of SRS application in local control of metastatic

disease. The findings of this study should be further validated by larger studies examining the significance of volumetric measurements of lesions.

Ethical Statement: The study was conducted by the Declaration of Helsinki and was approved by the Ethics Committee of the University Clinical Center of Serbia.

Conflict of interest: None to declare.

REFERENCES:

- Raghavendra AS, Ibrahim NK. Breast Cancer Brain Metastasis: A Comprehensive Review. *JCO Oncol Pract* 2024; 00:1-12. doi: 10.1200/OP.23.00794
- Derks SHAE, van der Veldt AAM, Smits M. Brain metastases: the role of clinical imaging. *Br J Radiol.* 2022; 95(1130): 20210944. doi: 10.1259/bjr.20210944
- Wang T, Chen J, Yang J, Fu M, Hua W, Jia W, et al. CSCO expert consensus on the diagnosis and treatment of breast cancer brain metastasis. *Transl Breast Cancer Res* 2022; 30:3:22. doi: 10.21037/tbcr-22-30
- Le Rhun E, Guckenberger M, Smits M, Dummer R, Bachelot T, Sahm F, et al. EANO-ESMO Clinical Practice Guidelines for diagnosis, treatment and follow-up of patients with brain metastasis from solid tumours. *Ann Oncol* 2021; 32(11): 1332-1347. doi: 10.1016/j.annonc.2021.07.016.
- Douri K, Iorio-Morin C, Mercure-Cyr R, Figueiredo G, Jean Touchette C, Masson-Côté L, et al. Response Assessment in Brain Metastases Managed by Stereotactic Radiosurgery: A Reappraisal of the RANO-BM Criteria. *Curr Oncol* 2023; 30(11): 9382-9391. doi: 10.3390/curroncol30110679
- Benzakoun J, Robert C, Legrand L, Pallud J, Meder JF, Oppenheim C, et al. Anatomical and functional MR imaging to define tumoral boundaries and characterize lesions in neuro-oncology. *Cancer Radiother* 2020; 24 (5): 453-62. doi: 10.1016/j.canrad.2020.03.005
- Macdonald DR, Cascino TL, Schold SC, Cairncross JG. Response criteria for phase II studies of supratentorial malignant glioma. *J Clin Oncol* 1990; 8: 1277-80. doi: 10.1200/JCO.1990.8.7.1277
- Galanis E, Buckner JC, Maurer MJ, Sykora R, Castillo R, Ballman KV, et al. Validation of neuroradiologic response assessment in gliomas: Measurement by RECIST, two-dimensional, computer-assisted tumor area, and computer-assisted tumor volume methods. *Neuro Oncol* 2006; 8(2): 156-65. doi: 10.1215/15228517-2005-005.
- Park JO, Lee SI, Song SY, Kim K, Kim WS, Jung CW, et al. Measuring response in solid tumors: Comparison of RECIST and WHO response criteria. *Jpn J Clin Oncol* 2003; 33: 533-7. doi: 10.1093/jjco/hyg093.
- Lin NU, Lee EQ, Aoyama H, Barani IJ, Barboriak DP, Baumert BG, et al. Response assessment criteria for brain metastases: proposal from the RANO group. *Lancet Oncology* 2015; 16: 270 - 8. doi: 10.1016/S1470-2045(15)70057-4.
- Wen PY, Chang SM, Van den Bent MJ, Vogelbaum MA, Macdonald DR, Lee EQ. Response Assessment in Neuro-Oncology Clinical Trials. *J Clin Oncol* 2017; 35(21): 2439 - 49. doi: 10.1200/JCO.2017.72.7511.
- Spalek MJ, Mandat T. Salvage Treatment for Progressive Brain Metastases in Breast Cancer. *Cancers* 2022; 14(4): 1096. <https://doi.org/10.3390/cancers14041096>
- Kim WH, Kim DG, Han JH, et al. Early significant tumor volume reduction after radiosurgery in brain metastases from renal cell carcinoma results in long-term survival. *Int J Radiat Oncol Bio Phys* 2012; 82(5): 1749-55. doi: 10.1016/j.ijrobp.2011.03.044.
- Van der Weide H, de Kunder S, Houben R, Bosmans G, Lambin P, Baumert BG. Influence of metastatic volume on local control and survival assessed by 3D volumetric measurements after radiosurgery in patients with brain metastases and planned observation. *Strahlenther Onkol* 2011; 187: 523 - 4.
- Yang DY, Sheehan J, Liu YS, Changlai SP, Pan HC, Chen CJ, et al. Analysis of factors associated with volumetric data errors in gamma knife radiosurgery. *Stereotact Funct Neurosurg* 2009; 87: 1 - 7. doi: 10.1159/000177622.
- Pan HC, Cheng FC, Sun MH, Chen CC, Sheehan J. Prediction of volumetric data errors in patients treated with gamma knife radiosurgery. *Stereotact Funct Neurosurg* 2007; 85: 184 - 91. doi: 10.1159/000101297
- Sharpton SR, Oermann EK, Moore DT, Schreiber E, Hoffman R, Morris DE, et al. The Volumetric Response of Brain Metastases After Stereotactic Radiosurgery and Its Post-treatment Implications. *Neurosurgery* 2014; 74: 9 - 16. doi: 10.1227/NEU.0000000000000190.
- Follwell MJ, Khu KJ, Cheng L, Xu W, Mikulis DJ, Millar BA, et al. Volume specific response criteria for brain metastases following salvage stereotactic radiosurgery and associated predictors of response. *Acta Oncologica* 2012; 51: 629-35. doi: 10.3109/0284186X.2012.681066.
- Kanayama N, Ikawa T, Ohira S, Hirata T, Morimoto M, Ogawa K, et al. Volumetric reduction of brain metastases after stereotactic radiotherapy: Prognostic factors and effect on local control. *Cancer Med* 2022; 11(24): 4806-15. doi: 10.1002/cam4.4809
- Oft D, Schmidt MA, Weissmann T, Roesch J, Mengling V, Masitho S, et al. Volumetric regression in brain metastases after stereotactic radiotherapy: time course, predictors, and significance. *Front Oncol.* 2020;10: 590980. <https://doi.org/10.3389/fonc.2020.590980>
- Popat S, Welsh L. Brain metastases in solid tumours: new guidelines for a new era. *Annals of Oncology* 2021; 32 (11): 1322-4. doi: 10.1016/j.annonc.2021.08.1992.
- Ocaña-Tienda B, Pérez-Beteta J, Romero-Rosales JA, Asenjo B, Ortiz de Mendivil A, Pérez Romasanta LA, et al. Volumetric analysis: Rethinking brain metastases response assessment. *Neuro-Oncology Advances* 2024; 6 (1): 1-9. <https://doi.org/10.1093/oaajnl/vdad161>
- Muacevic A, Kreth FW, Tonn JC, Wowra B. Stereotactic radiosurgery for multiple brain metastases from breast carcinoma. *Cancer* 2004; 100: 1705-11. <https://doi.org/10.1002/cncr.20167>
- Kowalchuk RO, Niranjana A, Hess J, Antonios JP, Zhang MY, Braunsstein S, et al. Stereotactic radiosurgery and local control of brain metastases from triple-negative breast cancer. *J Neurosurg* 2023; 138: 1608-14. doi: 10.3171/2022.10.JNS221900.
- Palmer JD, Trifiletti DM, Gondi V, Chan M, Minniti G, Rusthoven CG, et al. Multidisciplinary patient-centered management of brain metastases and future directions. *Neuro-Oncol Adv* 2020; 2(1): 1-17. doi: 10.1093/oaajnl/vdaa034
- Tonse R, Tom MC, Mehta MP, Ahluwalia MS, Kotecha R. Integration of Systemic Therapy and Stereotactic Radiosurgery for Brain Metastases. *Cancers* 2021; 13: 3682-97. <https://doi.org/10.3390/cancers13153682>
- Therasse P, Arbuck SG, Eisenhauer EA, Wanders J, Kaplan RS, Rubinstein L, et al. New guidelines to evaluate the response to treatment in solid tumors. *J Natl Cancer Inst* 2000; 92: 205-16. doi: 10.1093/jnci/92.3.205.

RANI TERAPIJSKI ODGOVOR NA GAMA NOŽ STEREOTAKSIČNU RADIOHIRUGIJU U SLUČAJU METASTAZA NA MOZGU KOD PRIMARNOG KARCINOMA DOJKE

Jovanović Marija^{1,4}, Davidović Kristina^{1,4}, Petković Ana², Šeha Biljana², Jeremić Danilo^{3,4}, Milićević Mihailo^{2,4}, Bogdanović Ivan^{2,4}, Rosanda Ilić^{2,4}

Sažetak

Uvod: Metastaze mozga su najučestaliji intrakranijalni malignitet adultne populacije, a u ženskoj populaciji najčešće potiču od primarnog karcinoma dojke. Incidencija metastaza mozga raste poslednjih godina usled bolje terapijske kontrole sistemske bolesti i bolje dijagnostičke stanja pacijenta. Primena stereotaksične radiohirurgije (stereotactic radiosurgery, SRS) kod pacijenata sa tumorima mozga ima za cilj da obezbedi kako lokalnu kontrolu bolesti, tako i očuvanje kvaliteta života i duže preživljavanje pacijenata. Cilj ovog rada je da proceni efekat SRS kod pacijentkinja sa metastazama mozga kod primarnog karcinoma dojke analizom parametara magnetno-rezonantnog prikaza (magnetic resonance imaging, MRI) mozga.

Metode: Kod 30 adultnih pacijentkinja načinjen je MRI endokranijuma pre i 3-6 meseci nakon SRS tumora. Radiološkom analizom izračunati su volumeni lezija pre i nakon SRS.

Ključne reči: metastaze mozga, karcinom dojke, stereotaksična radiohirurgija, magnetnorezonantni prikaz

Primljen: 16.07.2024. | **Revizija:** 06.08.2024. | **Prihvaćen:** 19.08.2024.

Medicinska istaživanja 2024; 57(3):115-121

Rezultati: Pacijentkinje su svrstane u četiri grupe prema terapijskom odgovoru: 1 – kompletni terapijski odgovor (CR) kod potpunog gubitka lezije, 2 – parcijalni terapijski odgovor (PR) u slučaju smanjenja volumena lezije za više od 50%, 3 – progresija bolesti (PD) kod povećanja volumena lezije za više od 25%, 4 – stabilna bolest (SD) ukoliko stanje pacijenta nije označeno kao PR ili PD. Od ukupnog broja pacijentkinja, CR je bi prisutan kod 0 (0%), PR kod 15 (50%), PD kod 1 (3%), a SD kod 14 (47%) pacijentkinja. Nakon primenjene SRS utvrđena je statistički značajna razlika u promeni volumena tumora ($p < 0.001$).

Zaključak: Radiološkom volumetrijskom analizom metastaza mozga nakon SRS ustanovljena je statistički značajna redukcija u volumenu lezija i time lokalna kontrola bolesti.